Diagram of a Tooth



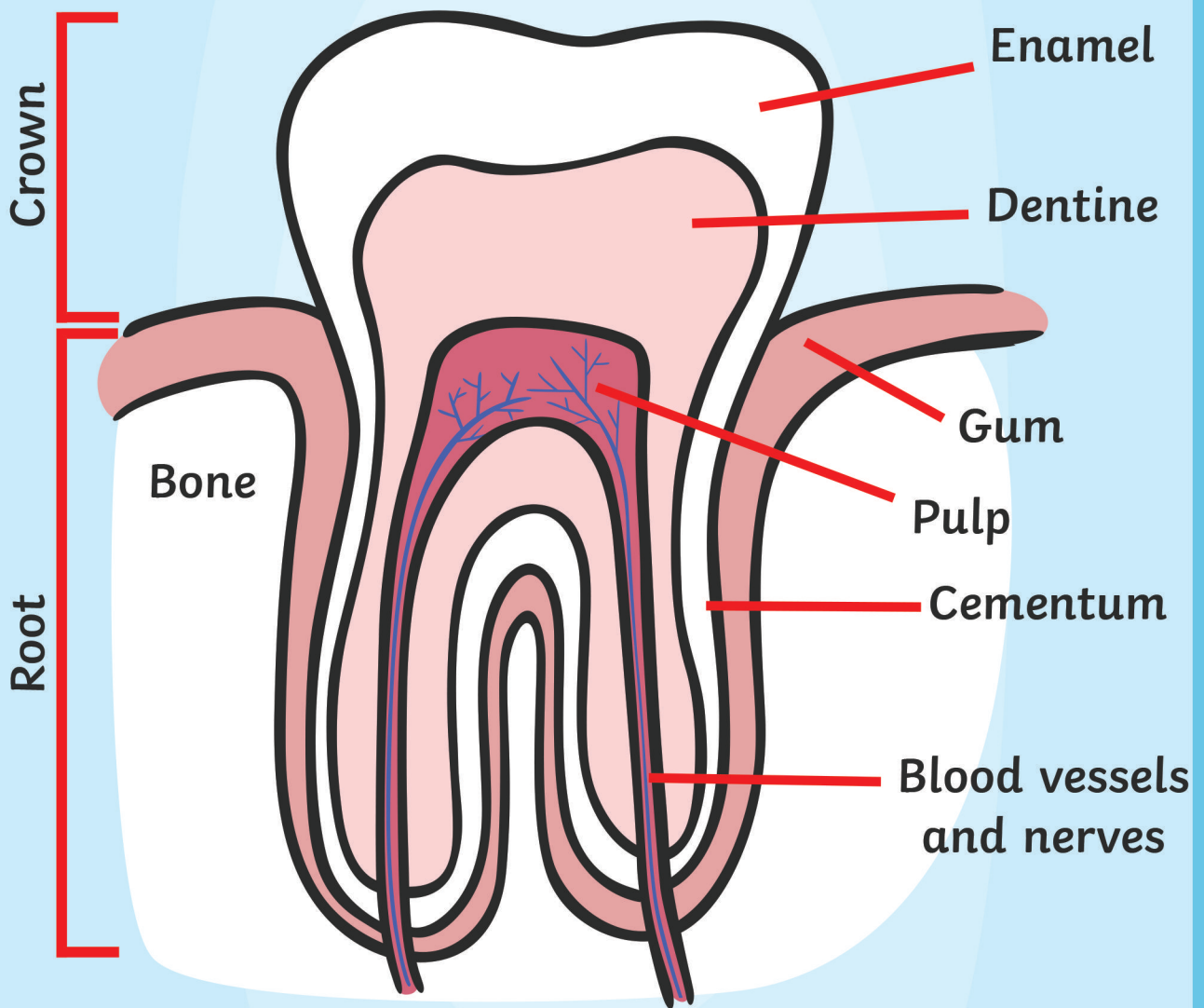

Incisor



Molar



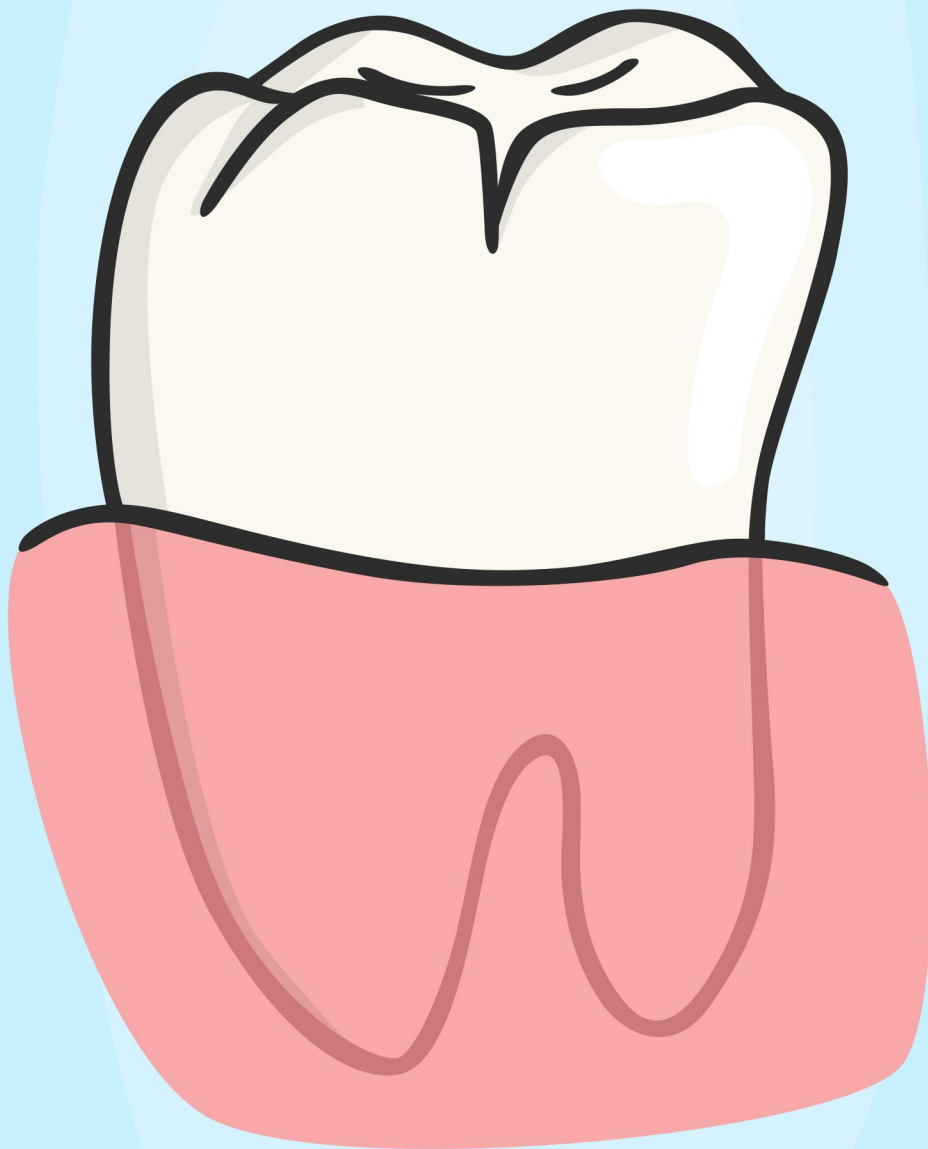

Canine



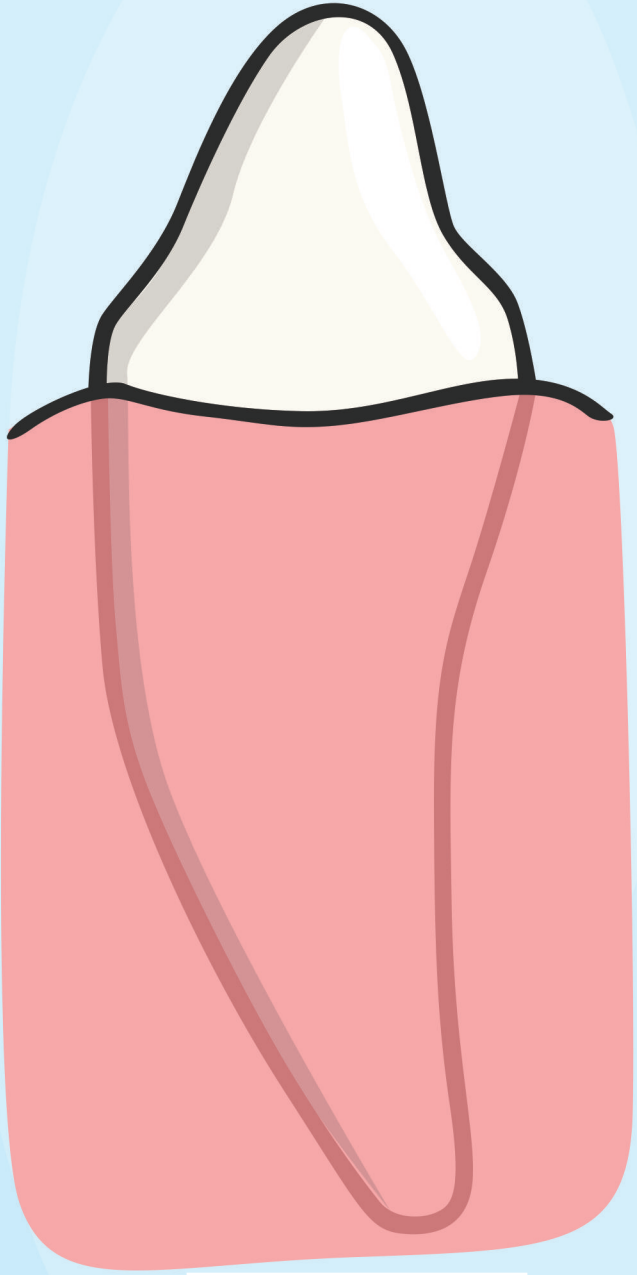

Premolar



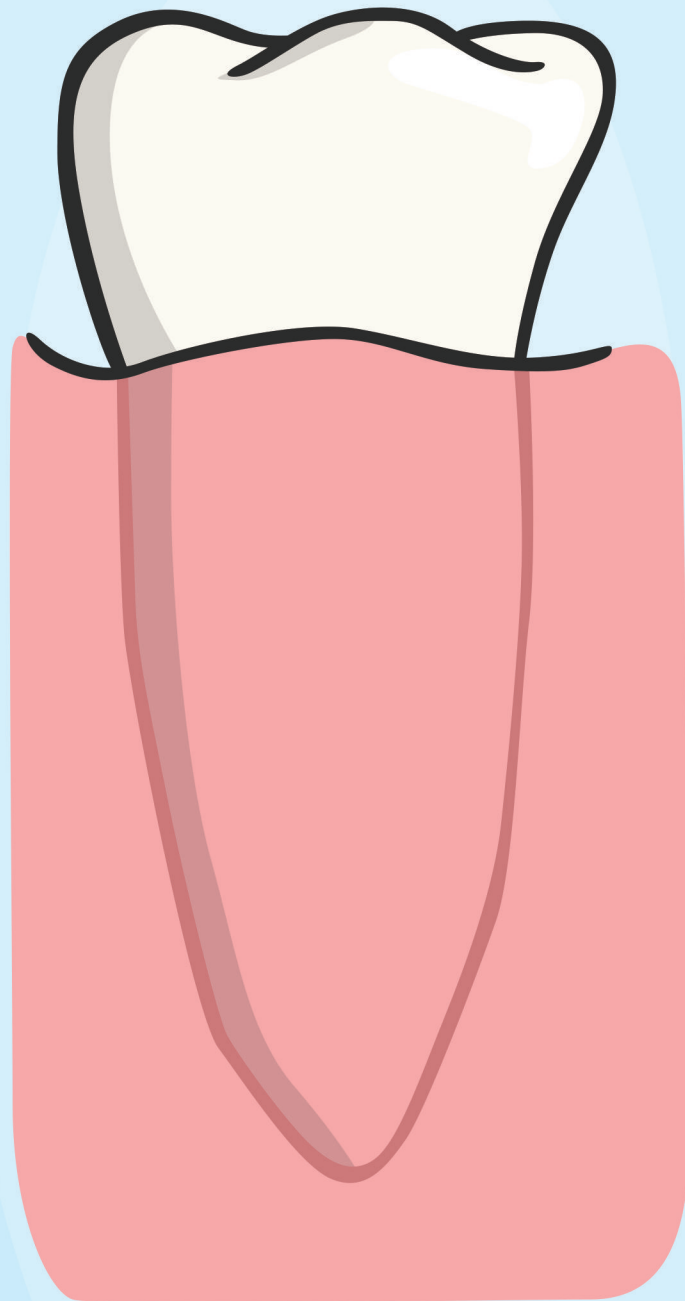

Wisdom Tooth or Third Molar

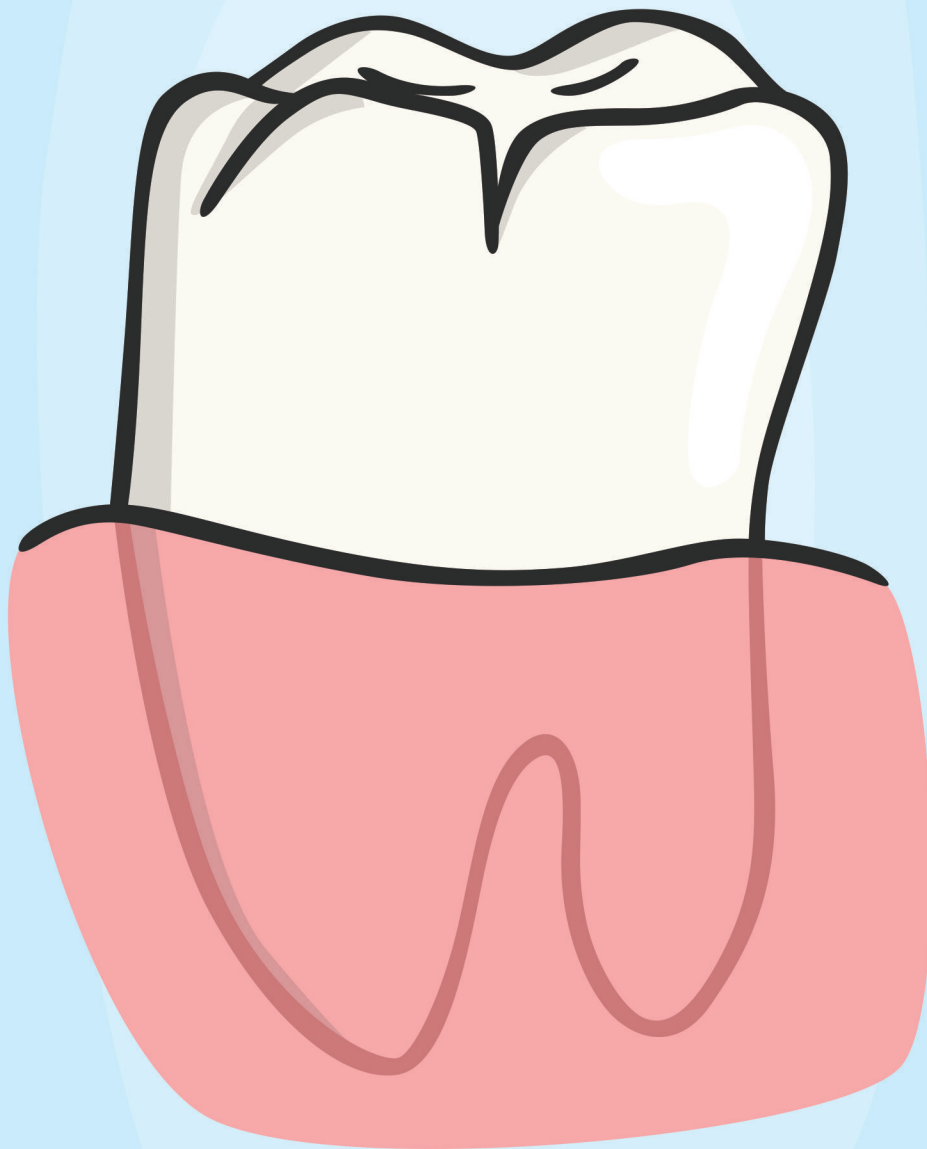

Diagram of the Mouth

